

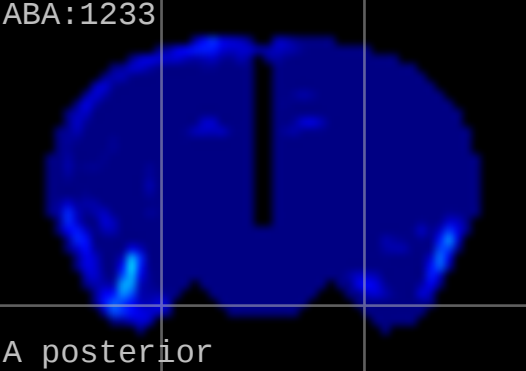


ABA:1233

A posterior

An axial brain scan image showing a cross-section of the brain. The image is predominantly blue, with a central vertical black line representing the midline. There are two bright blue spots on the left and right sides, likely representing areas of activation or interest. The text 'ABA:1233' is located in the top left corner, and 'A posterior' is located in the bottom left corner. A vertical white line is positioned to the right of the center, and a horizontal white line is positioned below the center.