

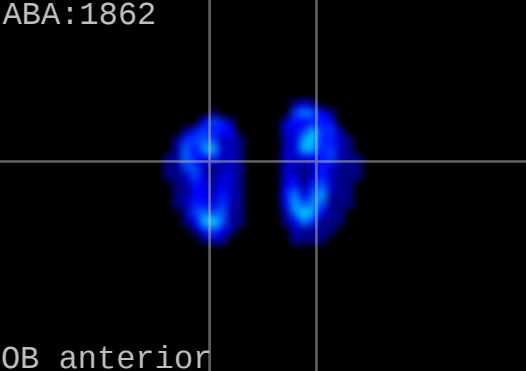


ABA:1862

OB anterior

A PET scan image showing two distinct blue spots of activity in the brain, positioned symmetrically on either side of a central vertical line. A horizontal line also crosses the image, intersecting the vertical line at the center. The spots are roughly circular and have a bright blue core that fades to a lighter blue at the edges. The background is black.