

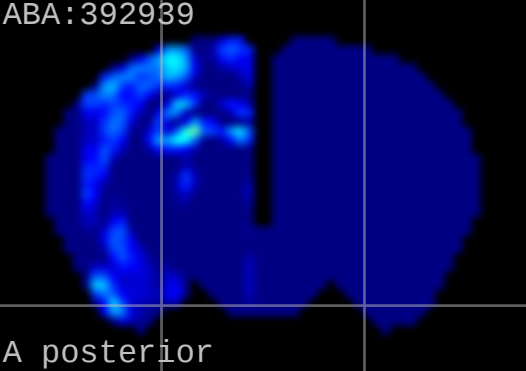


ABA : 392939

A posterior

A posterior brain scan showing a blue heatmap of activity. The image is a grayscale brain scan with a blue heatmap overlay. The heatmap shows a central region of high activity, with a vertical line of activity extending downwards. The activity is concentrated in the central region, with a vertical line of activity extending downwards. The activity is concentrated in the central region, with a vertical line of activity extending downwards. The activity is concentrated in the central region, with a vertical line of activity extending downwards.