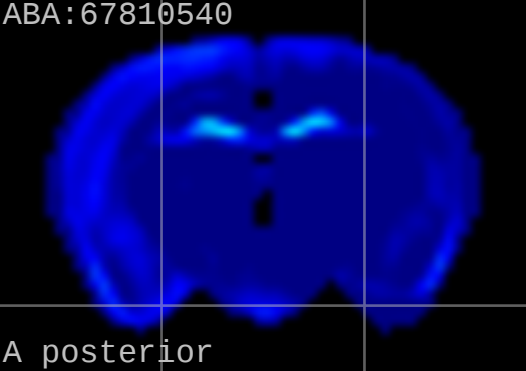


ABA:67810540

A posterior

An axial brain scan image showing a posterior view. The image is predominantly blue, with a central vertical line and two bright spots on either side of the midline. The text "ABA:67810540" is at the top and "A posterior" is at the bottom.