ABA: 67815939

Tg



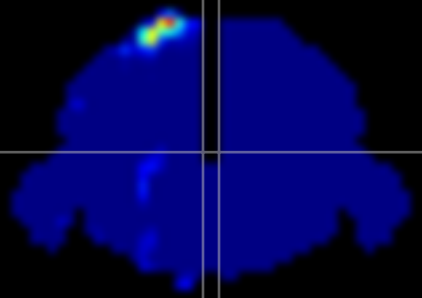

The image displays a brain scan, likely a PET or SPECT scan, showing a localized area of high activity (yellow/red) in the upper left quadrant, with the rest of the brain in blue. The image is divided into four quadrants by a vertical and horizontal line.