ABA:67936005

DG

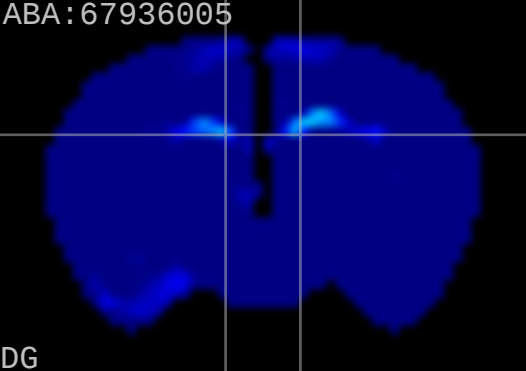

A coronal brain scan image, likely a PET or SPECT scan, showing a blue highlighted region in the dorsal ganglia (DG) area. The image is overlaid with a white crosshair. The text 'ABA:67936005' is in the top left and 'DG' is in the bottom left.