ABA: 68157396

ventral S

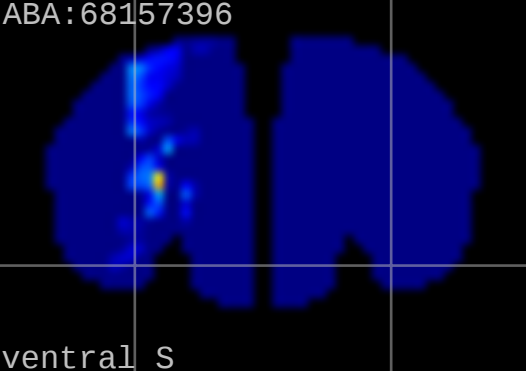

A brain scan image, likely a PET or SPECT scan, showing a cross-section of the brain. The image is predominantly blue and black, with a small, bright yellow/orange spot indicating a region of high metabolic or functional activity. This spot is located in the left hemisphere, near the center. The image is overlaid with a white grid.