

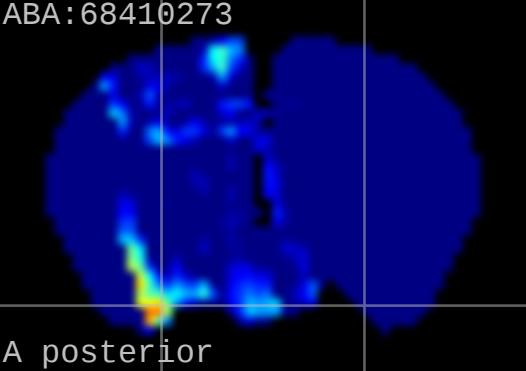


ABA: 68410273

A posterior

The image displays a brain scan, likely an fMRI or PET scan, with a color scale from blue (low activity) to yellow and orange (high activity). A prominent area of high activity is visible in the posterior region, specifically in the lower-left quadrant of the image. The rest of the brain shows relatively low activity, represented by blue. A white grid is overlaid on the image, with a vertical line passing through the center of the high-activity region and a horizontal line passing through the bottom of the image.