ABA: 68410530

A posterior

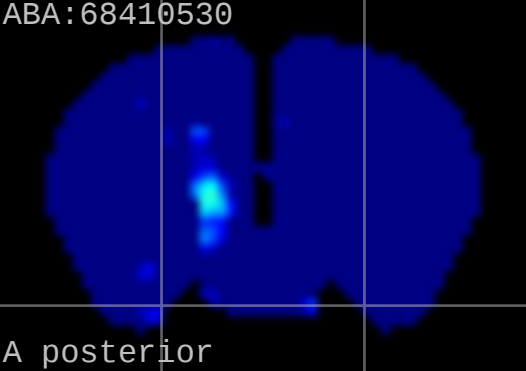

A brain scan image, likely a PET or SPECT scan, showing a localized area of high intensity (yellow/white) in the center, surrounded by a blue region, all on a black background. The image is overlaid with a white crosshair.