ABA: 68666475

A anterior

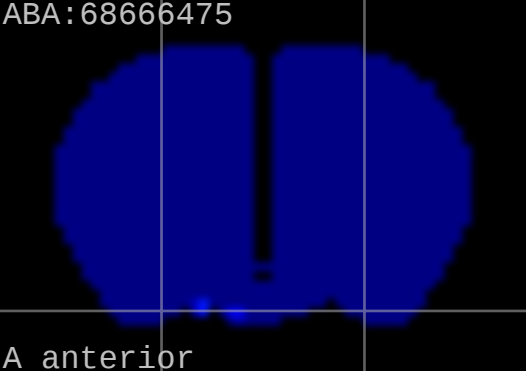

A blue brain scan image, likely a PET or SPECT scan, showing a cross-section of a brain. The image is predominantly blue with some darker areas. A vertical white line runs down the center of the image, and a horizontal white line runs across the middle. The intersection of these lines is at the bottom center of the image.