ABA: 68744600

ventral S

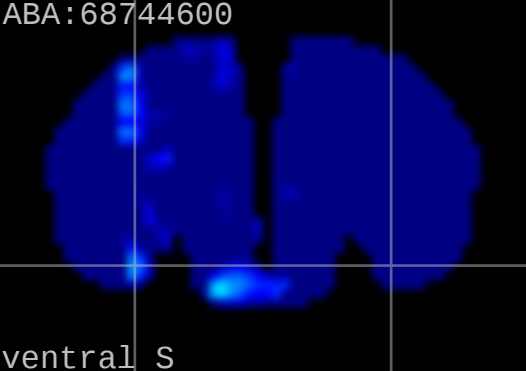

A brain scan image, likely an fMRI or PET scan, showing a cross-section of the brain. The image is predominantly black, with a blue highlighted region in the ventral area. A vertical line and a horizontal line intersect at the center of the brain, dividing it into four quadrants. The text "ABA: 68744600" is in the top left, and "ventral S" is in the bottom left.