

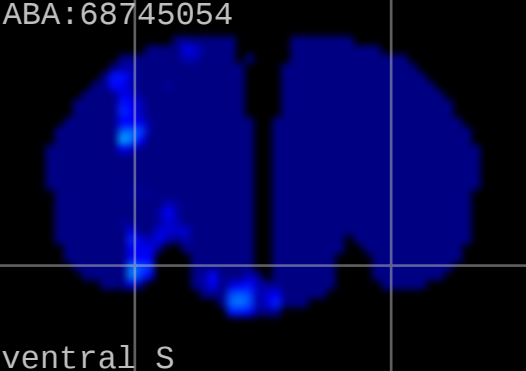


ABA: 68844331

ventral S

A coronal brain scan image showing a localized blue signal in the left hemisphere, labeled 'ventral S'. The signal is concentrated in the lower-left quadrant of the brain slice. The rest of the brain slice is dark blue. The image is overlaid with a white grid.