ABA: 69014506

VMH



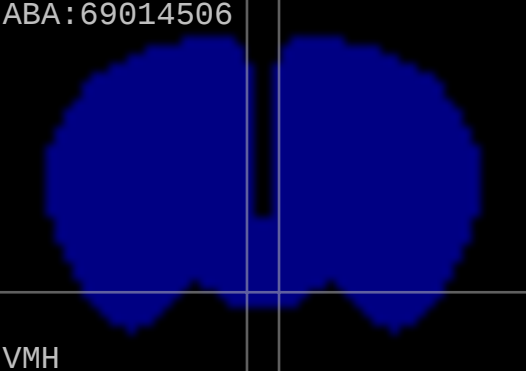

The image shows a coronal section of a brain. A large, irregularly shaped region in the medial prefrontal cortex is highlighted in a solid blue color. This region is roughly symmetrical across the midline but slightly more extensive on the left side of the image. The rest of the brain tissue is shown in grayscale. A white crosshair is centered on the brain, with a vertical line passing through the midline and a horizontal line passing through the lower part of the brain slice.