ABA:69352706

A anterior

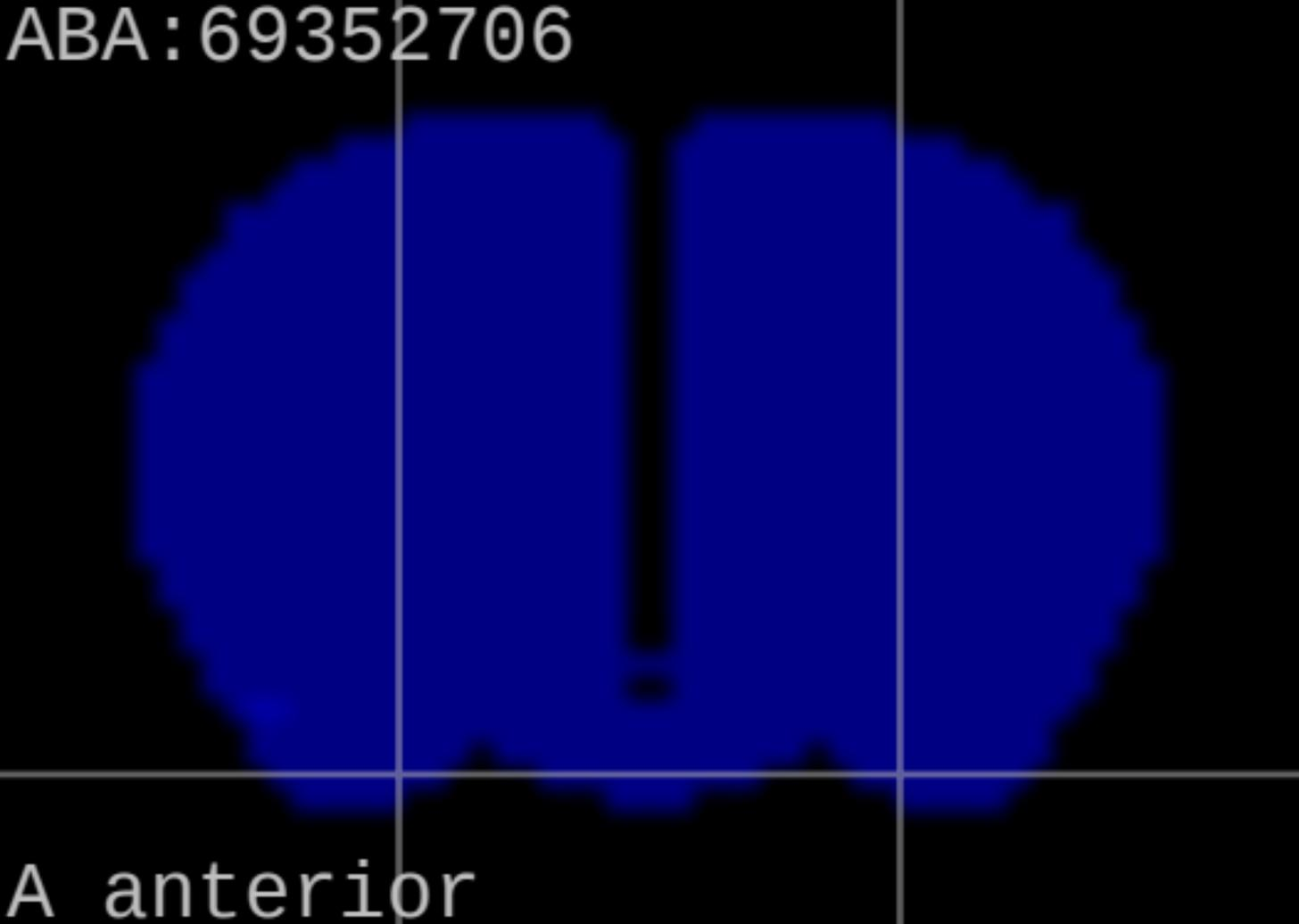

An axial brain scan slice with a blue highlighted region. The image is oriented with 'A anterior' at the bottom. The highlighted area is a large, roughly circular region in the posterior part of the brain, with a vertical line of higher intensity in the center. A vertical white line is drawn through the center of the brain, and a horizontal white line is drawn across the middle of the image.