

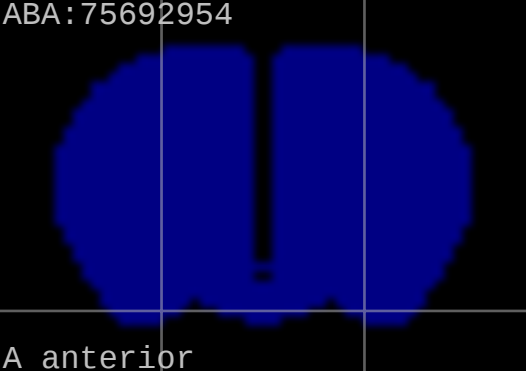


ABA: 69514756

A anterior

An axial brain scan slice with a blue highlighted region. The image is oriented with 'A anterior' at the bottom. A vertical line and a horizontal line intersect at the center of the brain slice. The blue region is located in the posterior part of the brain, primarily in the right hemisphere (viewer's left).