

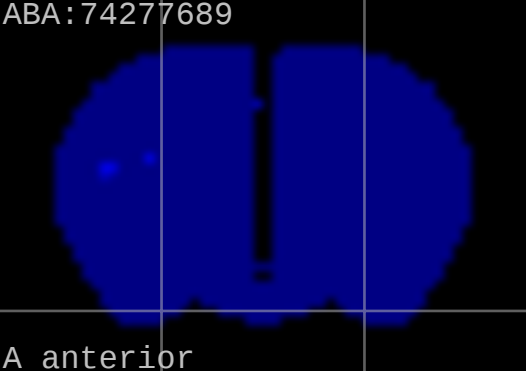


ABA: 69531127

A anterior

An axial brain scan showing a cross-section of the brain. The image is predominantly blue, with a central vertical line indicating the midline. The brain tissue is visible as a lighter blue area against a dark background. The text "ABA: 69531127" is located at the top left, and "A anterior" is at the bottom left. A vertical line is drawn through the center of the brain, and a horizontal line is drawn across the bottom of the image.