

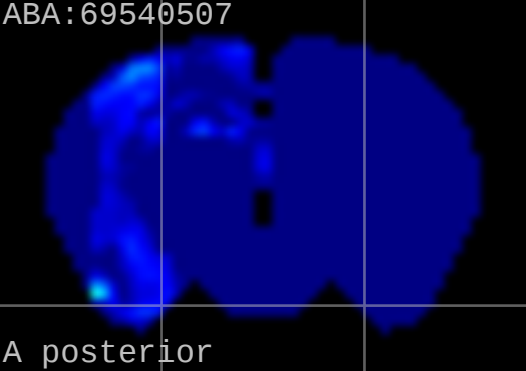


ABA: 69540507

A posterior

The image displays a cross-sectional scan of a brain, likely an axial slice. The brain tissue is represented by a blue color gradient against a black background. A vertical white line runs through the center of the brain, and a horizontal white line intersects it at the midline. The text 'ABA: 69540507' is located at the top left, and 'A posterior' is at the bottom left.