

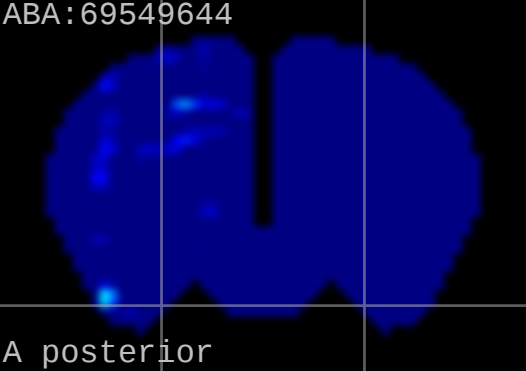


ABA : 69549644

A posterior

The image displays a cross-sectional scan of a brain, likely an axial slice, with a blue highlighted region. The brain is centered in the frame, and the blue area is located in the posterior (back) portion of the brain. The text 'ABA : 69549644' is positioned at the top left, and 'A posterior' is at the bottom left. A white crosshair is visible, with a vertical line passing through the center of the brain and a horizontal line passing through the bottom of the brain.