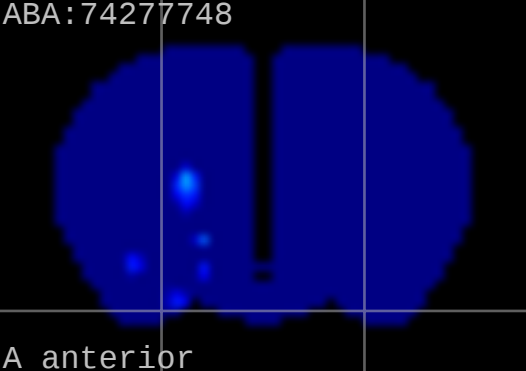


ABA: 69735634

A anterior

An axial brain scan showing a red region of interest in the central part of the brain, likely the corpus callosum. The image is overlaid with a white grid. The text 'ABA: 69735634' is in the top left, and 'A anterior' is in the bottom left.