

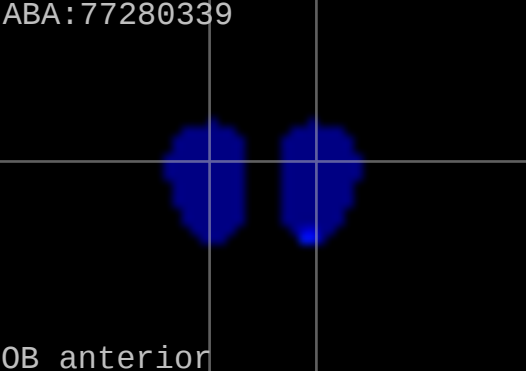


ABA:69887373

OB anterior

The image displays a brain scan with two prominent blue lobes positioned symmetrically in the center. A white crosshair is overlaid on the image, with a vertical line passing through the center of the lobes and a horizontal line intersecting them. The background is black, and the text 'ABA:69887373' is located in the top left corner, while 'OB anterior' is in the bottom left corner.