

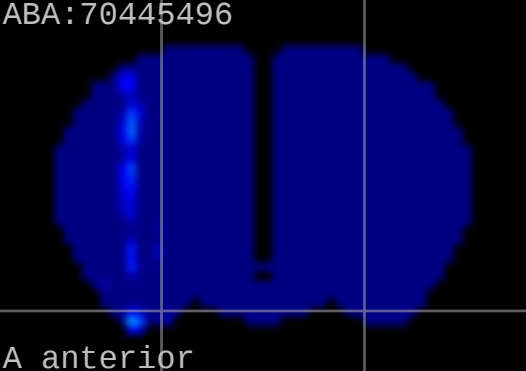


ABA:70445496

A anterior

An axial brain scan image showing a focal area of increased activity (red) in the anterior region. The image is overlaid with a white grid. The text "ABA:70445496" is in the top left, and "A anterior" is in the bottom left.