

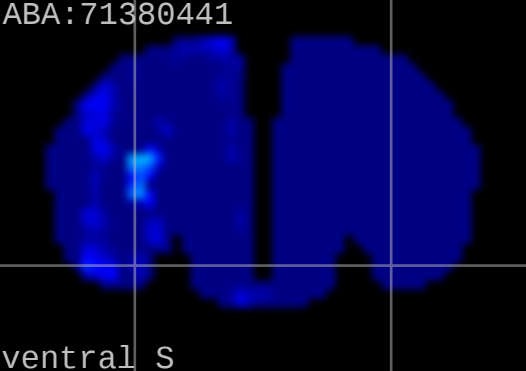


ABA:70717372

ventral S

A brain scan image, likely an fMRI or PET scan, showing a localized area of high activity (yellow/orange) on the left side of the brain. The rest of the brain is shown in blue. The image is labeled 'ABA:70717372' at the top and 'ventral S' at the bottom left. A white crosshair is visible on the image.