ABA:71494678

VMH

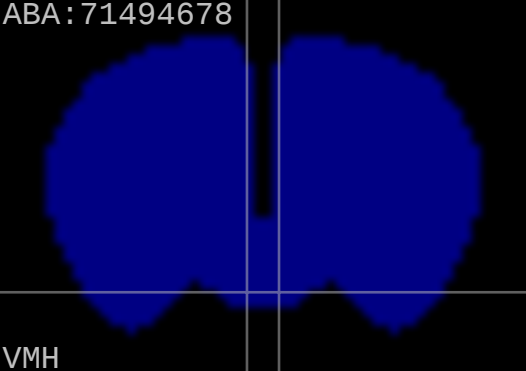

A coronal brain slice is shown with a blue highlighted region in the medial prefrontal cortex. The brain is oriented with the anterior side at the top. A vertical line and a horizontal line intersect at the center of the brain. The blue region is located in the medial prefrontal cortex, specifically in the area of the anterior cingulate cortex. The label 'ABA:71494678' is in the top left corner, and 'VMH' is in the bottom left corner.