ABA:71808618

A posterior

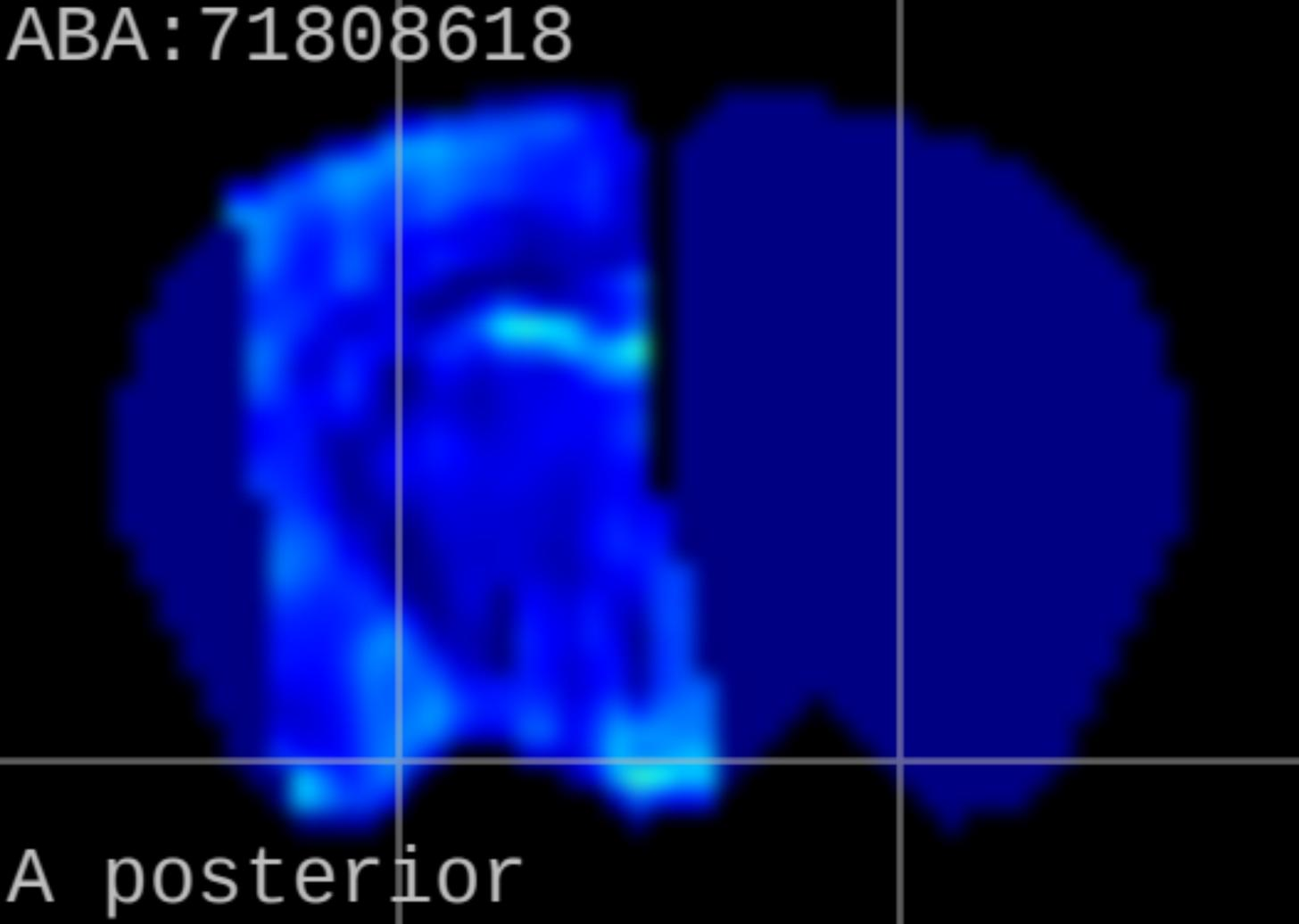

A brain scan image, likely an MRI or PET scan, showing a localized area of high intensity (yellow) in the posterior region, with the rest of the brain showing low intensity (blue). The image is overlaid with a white grid.