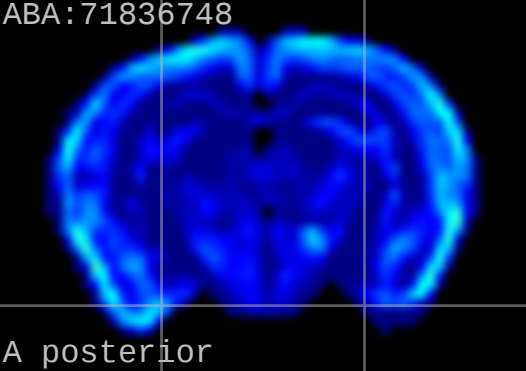


ABA: 71836748

A posterior

An axial brain scan image showing a posterior view. The image is predominantly blue, with a vertical white line indicating the location of the ABA: 71836748. The text "A posterior" is visible at the bottom left.