

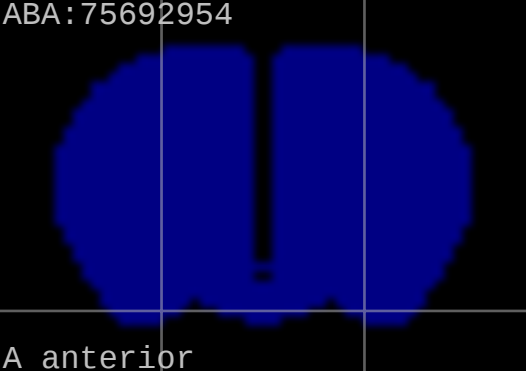


ABA:72109423

A anterior

An axial brain scan showing a blue-colored region of activation. The image is overlaid with a white grid consisting of a vertical line on the left side and a horizontal line at the bottom. The text 'ABA:72109423' is located at the top left, and 'A anterior' is at the bottom left.