ABA:73732145

OB anterior

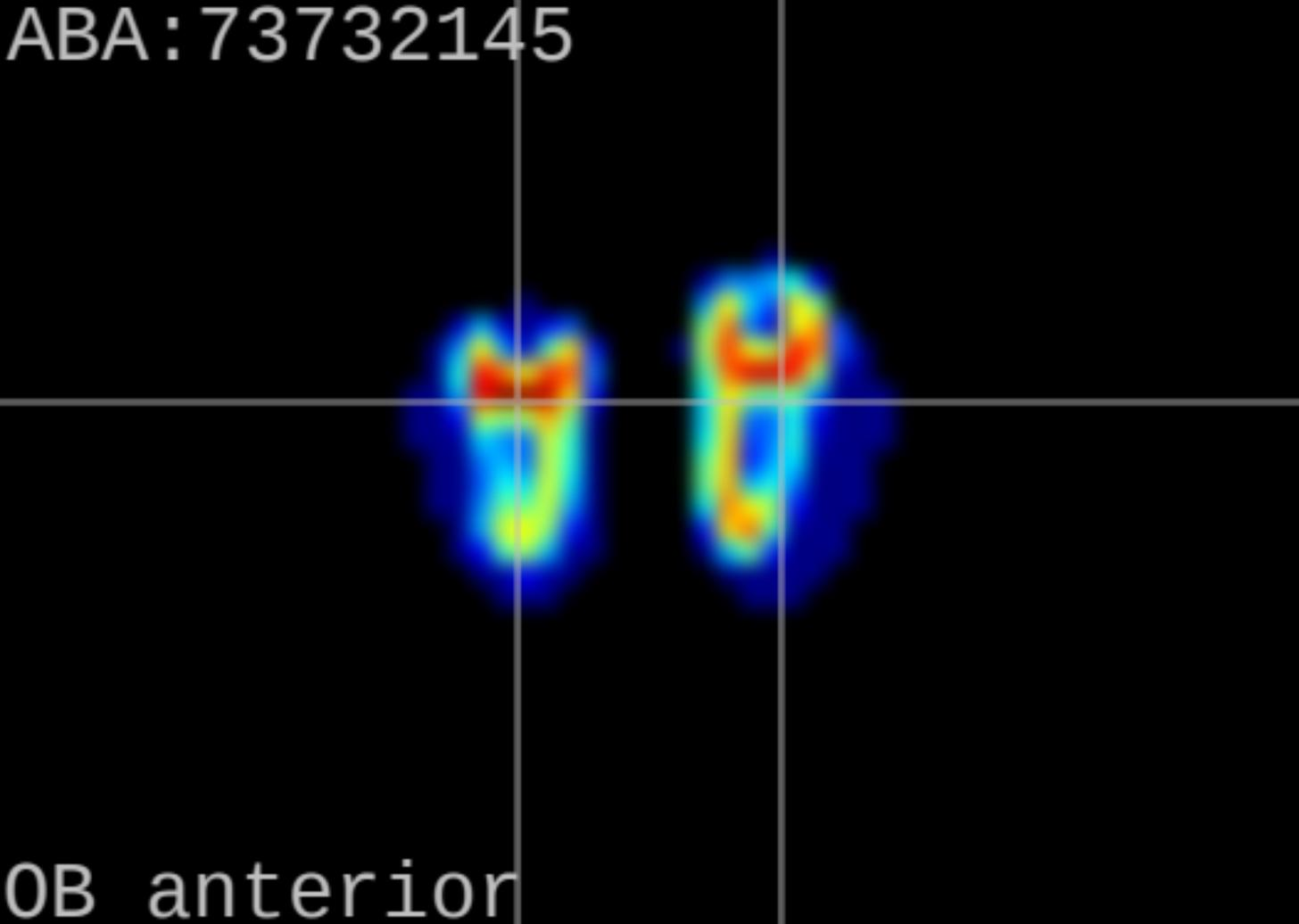

A brain scan image, likely an fMRI or PET scan, showing two clusters of activity in the occipital region. The clusters are colored in a gradient from blue (low activity) to red (high activity). The image is overlaid with a white crosshair. The text "ABA:73732145" is in the top left, and "OB anterior" is in the bottom left.