ABA:73929593

A anterior

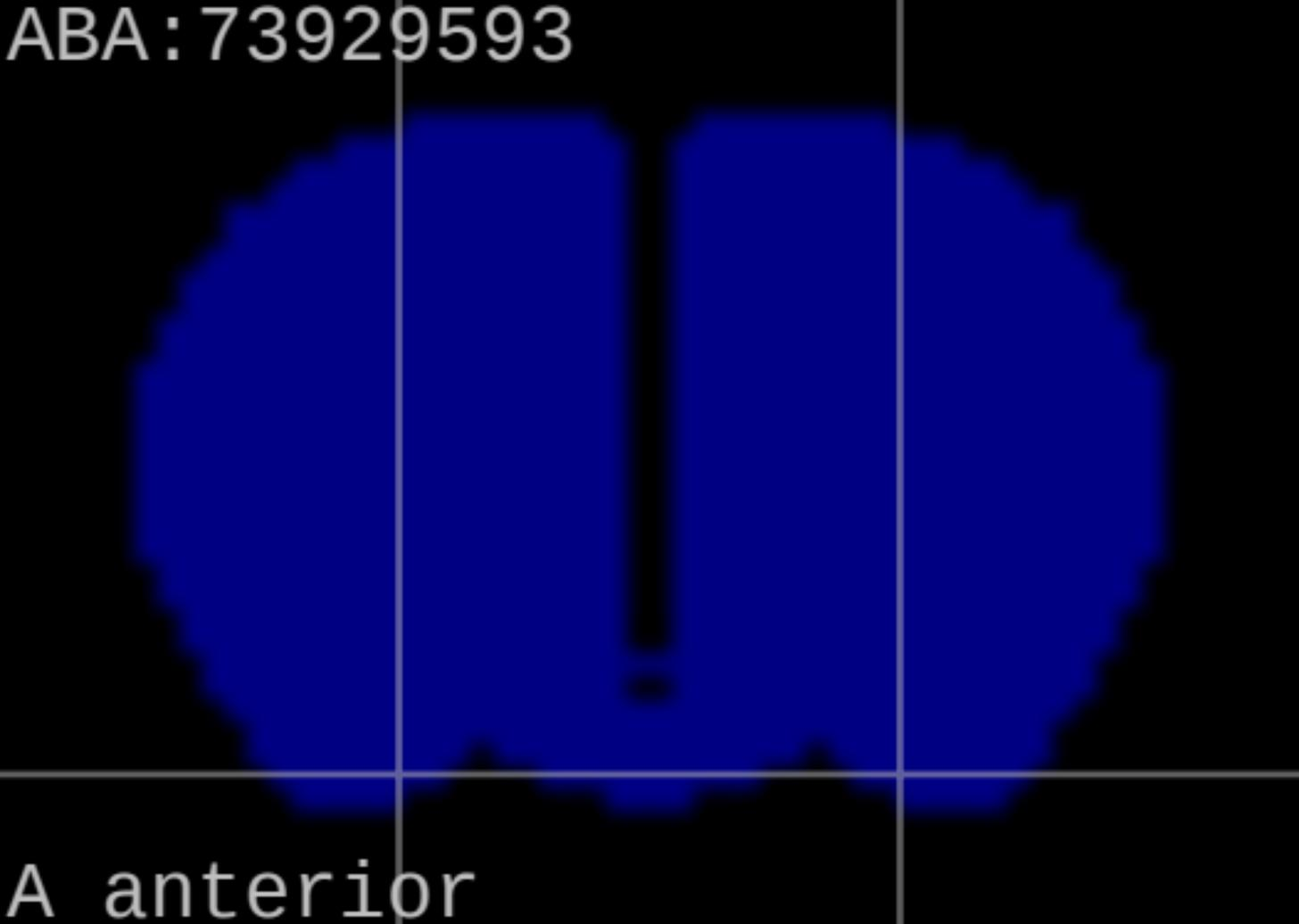

An axial brain scan showing a red region of interest in the central part of the brain, likely the corpus callosum. The image is overlaid with a white grid. The text 'ABA:73929593' is in the top left, and 'A anterior' is in the bottom left.