

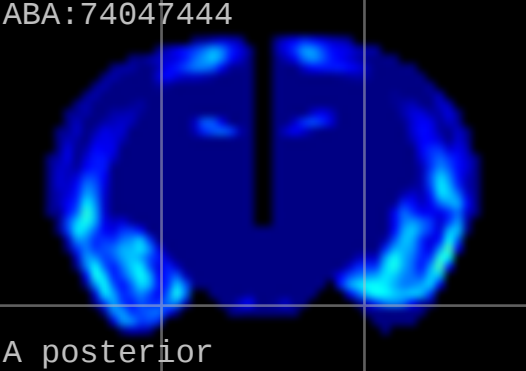


ABA: 74047444

A posterior

A posterior brain scan showing a blue and cyan heatmap of activity. The image is a cross-section of a brain, with the central sulcus visible. The activity is concentrated in the posterior regions, particularly in the occipital and parietal lobes. The color scale ranges from dark blue to bright cyan, indicating varying levels of intensity. A vertical line is drawn through the center of the brain, and a horizontal line is drawn below the brain, intersecting at the center.