

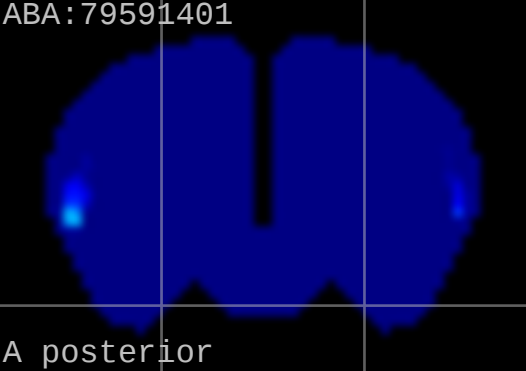


ABA: 74425541

A posterior



This is an axial PET scan of the brain. The image shows a cross-section of the brain with a color scale from blue (low activity) to yellow (high activity). A prominent, bright yellow-green area is visible in the right posterior region, indicating a focal area of increased metabolic activity. The rest of the brain shows relatively uniform, low-level activity represented by blue and light blue colors. A vertical white line is drawn through the center of the brain, and a horizontal white line is drawn across the bottom of the image.