ABA: 74513917

LH



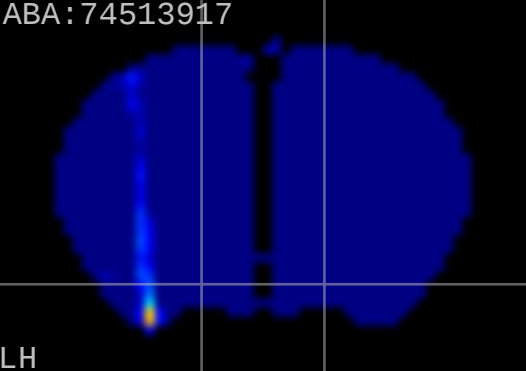

This is a brain scan image, likely an axial slice, showing a vertical blue line of activity on the left side of the brain. A small yellow/orange spot is visible at the bottom of this line. The image is overlaid with a white crosshair.