

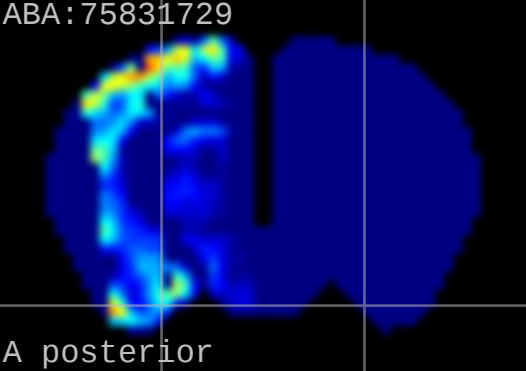


ABA: 75831729

A posterior

A brain scan image, likely an fMRI or PET scan, showing activation in the left hemisphere. The image is a grayscale representation of a brain slice, with a vertical line indicating the midline. The left side of the image (patient's right) shows a cluster of bright yellow and orange spots, indicating areas of significant activation. The right side of the image (patient's left) is mostly dark blue, indicating low or no activation. The text 'ABA: 75831729' is at the top left, and 'A posterior' is at the bottom left.