

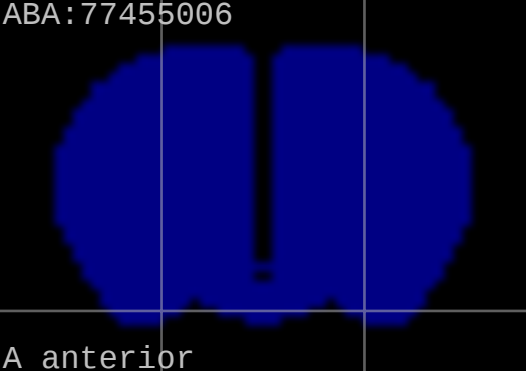


ABA:77455006

A anterior

An axial MRI scan of a human brain. The image is predominantly black, representing the cerebrospinal fluid and other non-highlighted tissues. A bright red, U-shaped region is visible in the center, representing a specific area of interest or pathology. A vertical white line runs through the center of the brain, and a horizontal white line is positioned below the brain's base. The text 'ABA:77455006' is located at the top left, and 'A anterior' is at the bottom left.