

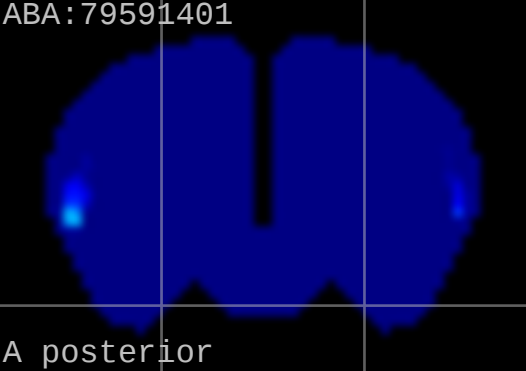


ABA: 79591401

A posterior

A posterior brain scan image showing two bright spots in the lateral regions. The image is a grayscale scan of a brain slice, with a vertical line indicating the midline. Two bright spots are visible, one on each side of the midline, in the lateral regions. The rest of the brain tissue is shown in a lighter gray tone.